BRIEF REPORTS

Transient ST Elevation: a Finding that May Be Frequent in Percutaneous Atrial Septal Defect Closure in Adults

José M. de la Torre Hernández, Mónica Fernández-Valls, José A. Vázquez de Prada, Álvaro Figueroa, Javier Zueco and Thierry Colman

Unidad de Hemodinámica y Cardiología Intervencionista. Servicio de Cardiología. Hospital Universitario Marqués de Valdecilla. Santander.

Transient ST elevation in inferior leads has been described as a rare complication during percutaneous atrial septal defect closure. We present a series of adult patients who underwent percutaneous atrial septal defect closure with the Amplatzer device and in whom transient ST changes were observed frequently.

Key words: Atrial septal defect. Catheterization. Electrocardiography.

Full English text available at: www.revespcardiol.org

INTRODUCTION

Interatrial communication (IAC) is the fourth most frequently encountered congenital heart malformation, and one of the most common in adults.^{1,2} As an alternative to surgical closure of *ostium secundum*, percutaneous closure procedures have been developed,³ with the aim of avoiding sternotomy and coronary bypass, thus reducing morbidity and length of hospital stay. Multiple devices have been developed, and the most recent of these, the auto-expandable Amplatzer device, seems to have the best properties with regard to safety and efficacy. Transient ST segment elevation in the inferior derivations during device implantation has been anecdotally reported (1 case in a series of 100 cases).⁴

Correspondence: Dr. J.M. de la Torre Hernández. Unidad de Hemodinámica. Hospital Marqués de Valdecilla. Avda. Valdecilla, s/n. 39008 Santander. Spain. Correo electrónico: chematorre@mundivia.es

Received 19 June 2001. Accepted for publication 18 september 2001.

Elevación transitoria del segmento ST: una alteración que podría ser frecuente durante el cierre percutáneo de comunicaciones interauriculares en adultos

La elevación transitoria del segmento ST en derivaciones inferiores ha sido descrita como rara complicación en el cierre percutáneo de comunicaciones interauriculares. Presentamos una serie de casos de cierre de comunicaciones interauriculares con el dispositivo Amplatzer en adultos en los que se observó dicha alteración de forma frecuente.

Palabras clave: Comunicación interauricular. Cateterismo cardíaco. Electrocardiografía.

In our experience with closure of IAC in adults with the Amplatzer device, we observed that ST segment elevation occurred much more frequently (6 out of 8 cases). We present these cases and develop a brief discussion concerning this finding.

CLINICAL CASES

From December 2000 to May 2001, 8 adults diagnosed with IAC *ostium secundum* and the need for its correction, with an average age of 49±15 years (range 23 to 69 years) underwent percutaneous closure with the Amplatzer device. Patient characteristics are listed in Table 1. In all patients a transesophageal echocardiogram (TEE) was performed to define the morphology and diameter of the defect. The conditions required were: *ostium secundum* IAC, maximum 30 mm diameter with a free border greater than 5 mm. The implant was performed under general anesthesia in all cases. The choice of the device was based on the size as defined by TEE and that provided by a balloon occluder. The procedure was carried out following the usual protocol described previously.⁵⁻¹⁰ We were parti-

Case	Sex	Age (years)	TEE	Device	History of heart disease	Elevation of ST segment
1	М	56	23	26	No	Yes +
2	W	59	15	17	No	Yes ++
3	М	23	30	32	No	No
4	W	46	25	28	No	Yes +
5	W	35	25	28*	No	No
6	W	49	24	28	No	Yes +
7	М	56	27	30	No	Yes +
8	W	69	18	22	No	Yes ++

TABLE 1. Characteristics of cases of interatrial communication treated with the Amplatzer device

*The device did not remain stable and was not ultimately implanted; TEE indicates diameter of the defect on transesophageal echocardiography; +, 1-3 mm elevation of the ST segment; ++, ST segment elevation >3 mm.

cularly careful with the introduction of the device into the sheath, which was performed under physiologic saline serum, and we performed the operation repeatedly until we were sure that no bubbles appeared in the serum upon extraction.

During the manipulation and implantation of the device in 6 of the 8 cases a transitory (<1-2 minutes) but significant elevation of the ST segment was observed in the inferior derivations (Figure 1). This elevation was variable in magnitude; in 2 cases it was greater than 3 mm and in the remaining 6 cases 1 to 3 mm, and was not associated with changes in arterial pressure, cardiac frequency, or arterial oxygen saturation, and, obviously, symptoms were not present as the patient was anesthetized.

In the first case in which we observed a marked ST segment elevation (case 2, 59-year-old woman) we performed coronary angiography, which revealed a significant lesion in the right proximal coronary artery. This was evaluated by intracoronary echography, which revealed a minimum luminal area of 3.5 mm², and we decided to treat the lesion with angioplasty. In the immediately preceding cases (younger patients), we also observed changes in the ST segment, but coronary angiography was not considered appropriate. In cases 7 and 8, the patients' age, coronary angiography had been performed previously, and was normal.

We did not observe changes in any patient on elec-

trocardiogram performed after the procedure. We also did not observe changes in the segmental contractility of the left ventricle on echocardiogram.

DISCUSSION

The transitory elevation of the ST segment in the inferior derivations has been described as a rare complication during the percutaneous closure of IAC with the Amplatzer device, and it has been attributed to the possible embolization of small air bubbles.⁴ This complication has been observed more frequently during other non-coronary percutaneous procedures, specifically mitral valvuloplasty (MVVP) with Inoue balloon. Vahanian et al¹¹ described this finding in 2.6%of MVVP procedures; it was observed upon deflating the balloon, and attributed it to air embolisms introduced into the right coronary artery, given the high location of the right coronary ostium in relation to the left in the decubitus supine position. In all cases, right coronary angiography was normal. Ludman et al¹² described this complication in a greater percentage of valobserving vuloplasties (7.4%), the elevation immediately before the balloon traversed the mitral valve, so that they considered it unlikely that an air embolism was the cause. These authors postulated the possible existence of ischemic or mechanical changes, or both (coronary spasm, deformation of the AV furrow, etc.) caused by the manipulation of rigid cathe-

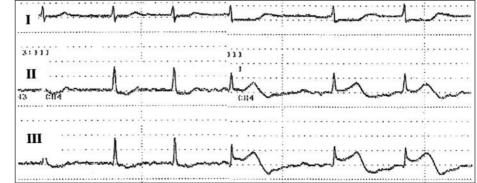

Fig. 1. Electrocardiography monitor recording that shows the ST segment elevation in derivations II and III.

De la Torre Hernández JM, et al. ST Elevation: A Finding in Atrial Septal Defect Closure



Fig. 2. Liberation of bubbles upon extracting the device from the sheath after the first introduction of same.

ters within the atria. As an alternative explanation, they proposed the possible embolization of small thrombi from the atrial wall, but the clinical picture associated with this complication is distinct from the transitory ST segment elevation observed.

In our series, transitory ST segment elevation in inferior derivations was frequently observed (in 6 of 8 cases). Initially, we thought this was due to an air embolus, and for this reason we were very careful in subsequent cases during the process of introducing the device into the sheath (Figure 2). The special care taken, together with the observation that the inadvertent injection of small air bubbles during coronary angiography produces infrequent electrocardiographic changes, makes us doubt that this etiology is the cause in all cases.

In the second case where the elevation was observed (in a 59-year-old woman), coronary angiography showed a significant lesion in the right coronary artery, without a clear causal lesion-ST segment change relationship. In the following cases in which we observed an ST segment elevation, young patients or older patients with normal coronary angiography were involved. Therefore, an alternative explanation to the air embolus would be the concurrence of transitory changes in the vasomotor tone and mechanical deformities of the AV furrow, or both, caused by the manipulation of the devices within the atria, causing compromise of the right coronary fluid.

The fact that this complication has only been communicated anecdotally could be explained by: a) very brief changes in ST segment time that could be imperceptible if they were not specifically being studied, and b) the published series are for the most part made up of children and young adults, in whom this finding is probably less frequent. Our series basically consists of adults, and the 6 patients in whom we observed the change were more than 46 years old. The greater size of the sheaths and devices in adults could influence these findings.

In any case, whatever the etiological mechanism, the only avoidable factor is the embolization of air, so that it is important to be very careful with the external manipulation of the device, checking several times that there are no air bubbles.

REFERENCES

- Dickinson DF, Arnold R, Wilkinson JL. Congenital heart disease among 160,480 liveborn children in Liverpool 1960 to 1969. Implications for surgical treatment. Br Heart J 1981;46:55-62.
- 2. Perloff JK, Child JS. Congenital heart disease in adults. Filadelfia: WB Saunders, 1991; p. 21-59.
- King TD, Thompson SL, Steiner C, Mills NL. Secundum atrial septal defects: nonoperative closure during cardiac catheterization. JAMA 1976:235;2506-9.
- Chan KC, Godman MJ, Walsh K, Wilson N, Redington A, Gibbs JL. Transcatheter closure of atrial septal defect and interatrial communications with a new self expanding nitinol double disc device (Amplatzer septal occluder): multicentre UK experience. Heart 1999;82:300-6.
- Bjornstad PG, Masura J, Thaulow E. Interventional closure of atrial septal defects with the Amplatzer device: first clinical experience. Cardiol Young 1997;7:277-83.
- Closure of atrial septal defect (ASD) by the Amplatzer septal occluder. Investigational plan. Golden Valley, MN: AGA Medical Corporation, 1996.
- Masura J, Gavora P, Formanek A, Hizaji ZM. Transcatheter closure of secundum atrial septal defects using the new self-centering amplatzer occluder: initial human experience. Cathet Cardiovasc Diagn 1997;42:388-93.
- Thanopoulos BD, Laskari CV, Tsaousis GS, Zarayelyan A, Vekiou A, Papadopoulos GS. Closure of atrial septal defects with the Amplatzer device: preliminary results. J Am Coll Cardiol 1998;31:1110-6.
- Wilkinson JL, Goth TH. Early clinical experience with use of the Amplatzer septal occluder device for atrial septal defect. Cardiol Young 1998;8:295-302.
- Zabala Arguelles JI, García E, Zunzunegui JI, Maroto E, Maroto C, Greco R et al. Cierre percutáneo de la comunicación interauricular: resultados a medio plazo de esta nueva opción terapéutica. Rev Esp Cardiol 2000;53:21-6.
- Vahanian A, Cormier B, Iung B. Percutaneous transvenous mitral commissurotomy using the Innoue balloon. Cathet Cardiovasc Diagn 1994; (Suppl 2):8-15.
- Ludman PF, Hildick-Smith D, Harcombe A, Shapiro LM. Transient ST-segment changes associated with mitral valvuloplasty using the Inoue balloon. Am J Cardiol 1997;79:1704-5.
- Fu XY, Zhang DD, Schiele F, Anguenot T, Bernard Y, Bassand JP. Complications de la valvuloplastie mitrale percutanee: comparasion entre tecnique du double balloon et technique d'Inoue. Arch Mal Coeur 1994;87:1403-11.
- Shaw TRD, Turnbull CM, Currie P, Flapan AD, Pringle S, Lee BC. A comparison of cylindrical and Inoue balloon techniques for mitral valvotomy in patients in the United Kingdom. Br Heart J 1994;72:486-91.