

Brief report

Cardiac Malformations in Patients With Pentalogy of Cantrell and Ectopia Cordis

Jesús de Rubens Figueroa,^{a,*} Erika Flor Sosa Cruz,^a Luisa Díaz García,^b and Daniel Carrasco Daza^c^a Departamento de Cardiología, Instituto Nacional de Pediatría, México DF, Mexico^b Departamento de Investigación, Instituto Nacional de Pediatría, México DF, Mexico^c Departamento de Patología, Instituto Nacional de Pediatría, México DF, Mexico

Article history:

Received 22 April 2010

Accepted 17 August 2010

Available online 8 June 2011

Keywords:

Congenital heart disease

Ectopia cordis

Pentalogy of Cantrell

Palabras clave:

Cardiopatía congénita

Ectopia cordis

Pentalogía de Cantrell

ABSTRACT

We studied 21 patients who presented with a diagnosis of pentalogy of Cantrell. Their mean age was 40 days. All patients presented with congenital heart disease. Six presented with ectopia cordis. Every patient was subjected to echocardiography. Double outlet right ventricle, an atrial septal defect and dextrocardia were seen in 5 patients (24%). Four patients survived. Seventeen died, 12 from sepsis or septic shock. Autopsies were performed on 10 patients. All of the ectopia cordis patients died. Pentalogy of Cantrell is uncommon, and its association with ectopia cordis indicates poor prognosis.

© 2010 Sociedad Española de Cardiología. Published by Elsevier España, S.L. All rights reserved.

Malformaciones cardiacas en pacientes con pentalogía de Cantrell y ectopia cordis

RESUMEN

Se estudió a 21 pacientes con diagnóstico de pentalogía de Cantrell. La media de edad era 40 días. Todos presentaron cardiopatía congénita y 6, *ectopia cordis*. A todos se les realizó ecocardiografía. La doble salida del ventrículo derecho, la comunicación interauricular y la dextrocardia se presentaron en 5 pacientes (24%). Sobrevivieron 4 y fallecieron 17, de los que 12 cursaron con sepsis y/o shock séptico. A 10 se les realizó autopsia. Todos los pacientes con *ectopia cordis* fallecieron. La pentalogía de Cantrell es una entidad poco frecuente. Su asociación con *ectopia cordis* es de mal pronóstico.

© 2010 Sociedad Española de Cardiología. Publicado por Elsevier España, S.L. Todos los derechos reservados.

INTRODUCTION

The literature contains few reports of ectopia cordis (EC). Its incidence is just 5.5-7.9/million births and it represents just 0.5%-0.8% of congenital heart disease.¹⁻⁵

The first case was reported by Neil Stenonis, who described a child with an open sternal line and protruding heart, liver and spleen.² In 1706, Haller and Martínez separately reported cases of EC.^{6,7} The etiology of this problem is probably sporadic and multicausal transmission; the pathogeny of the problem is unknown.⁸

In 1958 Cantrell, Haller and Ravitch associated EC with other anomalies of the mid-line, including supraumbilical defects and defects of the lower sternum, the anterior diaphragm, the pericardium and intracardium, which together came to be known as pentalogy of Cantrell (PC).⁹ Cardiologial diagnosis can be made via fetal or postnatal transthoracic ultrasound.³ The present work reports the prevalence of heart disease and the clinical progress of a series of patients cared for at our center.

METHODS

A retrospective, longitudinal, observational study was made of the medical records of patients with PC who received assistance between February 1971 and January 2009. Initial diagnoses were made using M mode or two-dimensional transthoracic echocardiography employing an Aloka Model 870 apparatus. After the year 2000, M mode, two-dimensional, continuous Doppler, pulsed Doppler or color Doppler echocardiography was performed using a Hewlett Packard 5.500 apparatus with 5-8 MHz transducers. The classification of Cantrell and Davies was used to define the site of clinical involvement.^{9,10}

A descriptive statistical analysis was performed, categorical variables were recorded as simple frequencies, continuous variables as measures of central tendency, and associations were sought using the χ^2 test.

RESULTS

Over the 38-year study period, 21 patients were diagnosed with PC, of whom 6 suffered EC (Fig. 1).

Ages at the time of diagnosis ranged from 1-365 days (mean 40 days). Locations of the PC defects were: supraumbilical (omphalocele) in 13 patients (62%), the lower sternum (bifid

* Corresponding author: Servicio de Cardiología, Avda. Insurgentes Sur 3700-C, Colonia Insurgentes Cuicuilco, Delegación Coyoacán, 04530 México DF, Mexico.

E-mail address: derubens@hotmail.com (J. de Rubens Figueroa).



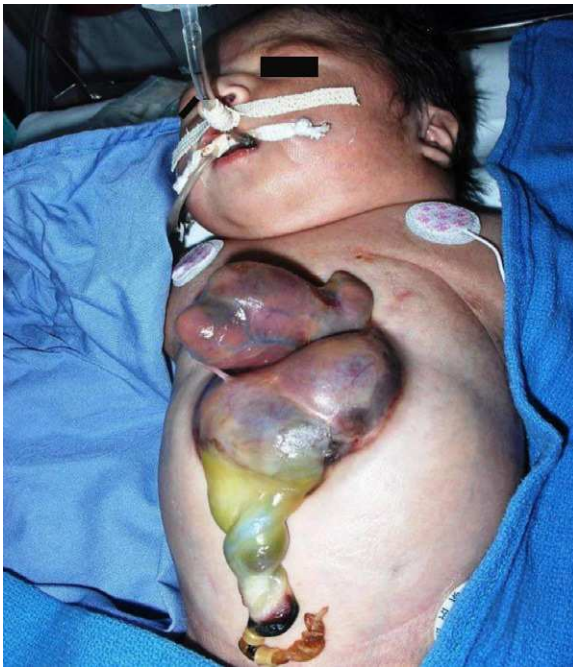

Figure 1. Ectopia cordis.

sternum) in 13 (62%), the lower diaphragm (diaphragmatic hernia) in 11 (52%), and the pericardium in 1 (9.5%) (Table 1).

All patients were diagnosed extrauterinely (Fig. 2); four underwent cardiac catheterization and 10 underwent autopsy.

Table 1
Clinical Characteristics of Patients With Pentalogy of Cantrell

Patient	Classification	Clinical problem
1	V	EC, C
2	IV, V	EC, C, AP, prosencephaly
3	V	EC, C
4	I, V	EC, C, O
5	I, V	EC, C, O
6	I, V	EC, C, O, cleft lip and palate
7	I, II, V	AX, C, O
8	II, V	AX, C, diastasis recti abdominis
9	I, II, V	G, C, cleft sternum
10	II, III, V	AX, C, DH, atrophy of the corpus callosum, athymic
11	I, II, III, V	AX, C, O, DH
12	I, II, III, V	AX, C, G, DH
13	I, II, III, V	AX, C, O, DH
14	I, II, III, V	AX, C, O, DH, absence of left pectoral muscle
15	II, III, V	AX, C, DH
16	III, V	C, DH
17	II, III, V	C, DH, xyphoid deformity, cleft lip and palate
18	I, II, V	AX, C, G, hare lip
19	I, III, V	DH, C, O
20	I, II, III, V	AX, C, DH, O
21	I, II, III, V	AX, C, DH, G

I, supraumbilical defect; II, defect of the lower sternum; III, defect of the anterior diaphragm; IV, defect of the pericardium; O, omphalocele; V, intracardiac defect; AP, absence of pericardium; AX, absence of xyphoid; C, cardiopathy (heart disease); DH, diaphragmatic hernia; EC, ectopia cordis; G, gastroschisis.

All 21 patients suffered congenital heart disease. Nine patients (43%) suffered non-complex heart disease, 4 patients (19%) had dextrocardia (2 with an atrial septal defect [ASD], 1 with ASD and persistent ductus arteriosus [PDA], and 1 with a ventricular septal defect [VSD] with associated PDA), and 5 patients (24%) had left-right short circuits (2 with ASD, 2 with VSD, ASD and PDA, and 1 with VSD and PDA). Twelve patients (57%) presented with complex heart disease: 1 patient (5%) with dextrocardia, ASD, left ventricular diverticulum (LVD) and right isomerism; 5 patients (24%) with double outlet right ventricle (DORV) (1 with atrioventricular discordance and ASD, 1 with pulmonary stenosis [PS], 1 with PDA, and 2 with Taussig-Bing syndrome, PDA and left superior vena cava [LSVC]); 3 patients (14%) with a hypoplastic left ventricle (2 of these patients had LVD, PDA and LSVC and 1 had mitral atresia; transpositions of the great arteries were seen in 1 patient who also had VSD and PS), 1 patient had pulmonary atresia with a complete interventricular septum and LSVC; and the last patient had a single atrium and ventricle and no pericardium (Table 2).

Of the 12 patients with complex heart disease, 4 suffered EC. Of the 9 patients who had non-complex heart disease (ASD, VSD or PDA), 2 had EC with ASD and dextrocardia and other with ASD only ($\chi^2 = 0.81$; $P = .59$). No significant association was seen between EC and either type of heart disease.

All patients received pharmacological treatment. Non-cardiac surgery to repair mid-line defects was performed on 7 patients (33%). Four patients (19%) – 1 with EC and 3 without – underwent heart surgery. None of the 4 patients (19%) who survived had EC. Seventeen patients (81%) died between the first day and fifth month of life. The causes of death were: sepsis 6 patients, septic shock 4 patients, cardiogenic shock 3 patients, heart failure

Table 2
Heart Diseases of Patients With Pentalogy of Cantrell

Patient	Heart disease
1	Dextrocardia, ASD [*]
2	Single atrium, tricuspid stenosis, VSD, HLV, PS [*]
3	LVD, HLHS, ASD, PDA, LSVC [*]
4	Pulmonary atresia, PDA, ASD, LSVC [*]
5	Atrioventricular discordance, ASD, DORV [*]
6	ASD [*]
7	ASD, VSD, PDA
8	RVD, ASD
9	LVD, HLHS, LSVC
10	DORV, PS
11	VSD, PDA
12	DORV, PDA
13	Taussig-Bing syndrome type, DORV
14	Dextrocardia, ASD
15	Taussig-Bing syndrome type, DORV, PDA, LSVC
16	Dextrocardia, PDA
17	LVD, dextrocardia, right isomerism, ASD
18	HLHS with mitral atresia
19	Dextrocardia, VSD, PDA
20	Transposition of the large arteries, VSD, PS, PDA
21	VSD, ASD, PDA

ASD, atrial septal defect; DORV, doublet outlet right ventricle; HLHS, hypoplastic left heart syndrome; HLV, hypoplastic left ventricle; LSVC, left superior vena cava; LVD, left ventricle diverticulum; PDA, persistence of the ductus arteriosus; PS, pulmonary stenosis; RVD, right ventricle diverticulum; VSD, ventricular septal defect.

^{*} With ectopia cordis.

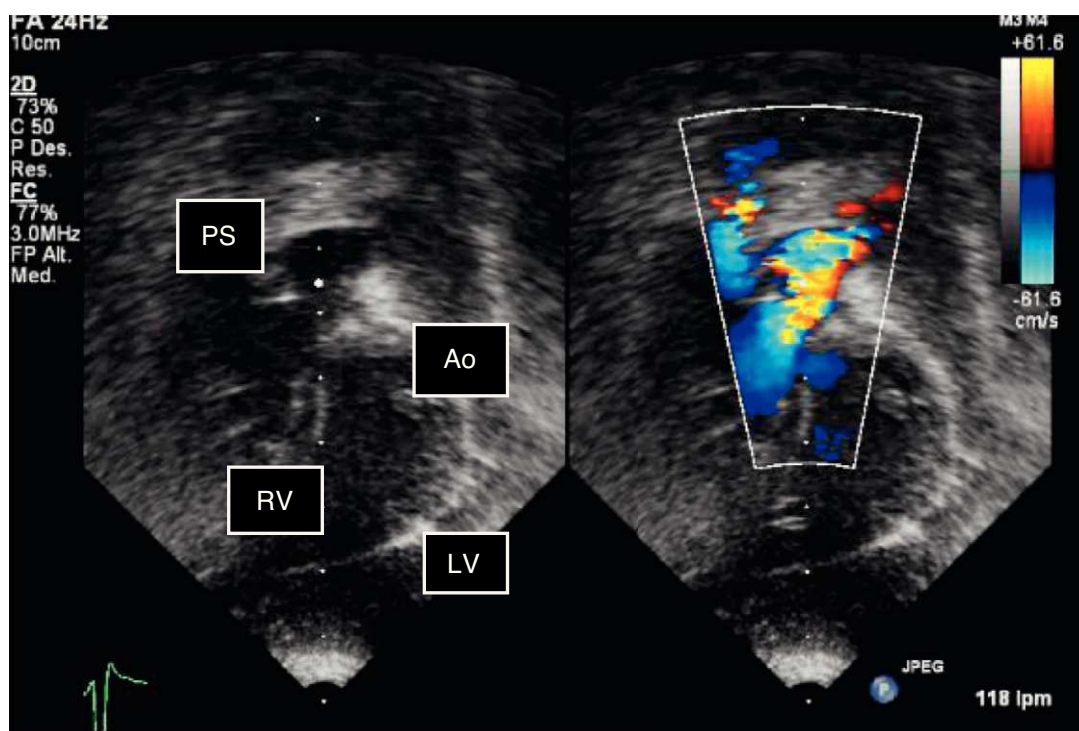

Figure 2. Two-dimensional echocardiogram in color: subcostal view of the outlet tract. Note the double outlet right ventricle and pulmonary stenosis. Ao: aorta; LV: left ventricle; PS: pulmonary stenosis; RV: right ventricle.

1 patient, multiorgan failure 1 patient, heart failure plus sepsis 1 patient, and mixed (cardiogenic plus septic) shock 1 patient.

All patients who presented with EC died, as did 73% of those who did not have EC. Ten (59%) of the 17 patients who died underwent autopsy; anatomopathological and clinical diagnoses were in agreement in all cases.

DISCUSSION

The embryonic problem associated with EC lies in the abnormal migration of the splanchnic and somatic mesoderm. This affects the development of the heart and the major vessels, with the premature breakage of the chorion or vitelline sac at around day 14-18 of gestation leading to a mid-line defect.^{7,11}

The literature reveals some 80% of patients with PC to have congenital heart disease. The most common problems are VSD (100%), ASD (53%), PS (33%), tetralogy of Fallot (TF) (20%) and LVD (20%).^{12,13} All the present patients (with or without EC) suffered congenital heart disease, with the different forms showing different prevalence. The most common heart abnormalities were DORV (5 patients) and ASD (4 patients), although two more patients were associated with PDA and VSD. Dextrocardia was also quite commonly seen while ventricular diverticulum was less frequent (Table 2).

The patients with EC more commonly suffered complex heart disease, but not significantly so with PC also suffered associated malformations^{7,12} (Table 1).

Magnetic resonance was a useful diagnostic aid when examining thoracoabdominal lesions. Echocardiography was, however, performed in all patients since it reveals intracardial malformations and hemodynamic problems.

It is commonly recommended that initial surgery treat thoracoabdominal defects when these are not restrictive, and that

heart lesions be corrected later.^{11,14,15} However, other authors recommend the correction of intracardiac lesions before making any attempt to reconstruct the thorax and abdominal walls, especially if the association of lesions is complex.^{2,5,8,16,17} The main problem to avoid in the peri- and postoperative periods is the appearance of high abdominal and intrathoracic pressure. This reduces the venous return, inducing a reduction in cardiac output and the appearance of arrhythmias.¹⁴ Mortality in children with EC is high; no more than 5% survive.¹¹ Children with PC who also have EC, pulmonary hypoplasia or complex heart disease, or who undergo surgery late, all face a poor prognosis.³ Very few such children survive attempts at surgical repair, the main causes of death being tachy-arrhythmias, bradycardia, low blood pressure, rupture of the diverticulum, and heart failure.^{14,18} Nonetheless, some children with mild thoracoabdominal abnormalities have survived to adulthood.¹⁹

CONFLICTS OF INTEREST

None declared.

REFERENCES

1. Leca F, Thibert M, Khoury, Fermont L, Laborde F, Dumez Y. Extrathoracic heart (ectopia cordis). Report of two cases and review of the literature. *Int J Cardiol.* 1989;22:221-8.
2. Amato JA, Douglas IW, Desai U, Burke S. Ectopia cordis. *Chest Surg Clin North Am.* 2000;10:297-316.
3. Theera T, Chanane W, Pannee S, Supreeya W. Prenatal sonographic diagnosis of ectopia cordis. *J Clin Ultrasound.* 1999;27:440-5.
4. Repondek M, Janiak K, Wloch A. Fetal echocardiography in ectopia cordis. *Pediatr Cardiol.* 2000;21:249-52.
5. Serrano Gómez SG, Bermúdez Sosa MT, Palma Hernández E, Del Castillo Salceda LF, Pinzón Muslera O, Hernández Cortés B, et al. Ectopia cordis: manejo multidisciplinario con resultado exitoso. *Ginecol Obstet Mex.* 2006;74:439-43.

6. Byron F. Ectopia cordis: report of a case with attempted operative correction. *J Thorac Surg.* 1949;17:717-22.
7. Amato JJ, Douglas WI, Desai U, Burke S. Ectopia cordis. *Chest Surg Clin North Am.* 2000;10:297-316.
8. Hernández M, Jiménez S, Ortega F, Solorio S, Martínez E, David GF, et al. Pentalogía de Cantrell. A propósito de un caso. *Arch Cardiol Mex.* 2006;4:202-7.
9. Cantrell RJ, Haller A, Mark M, Ravitch MD. A syndrome of congenital defects involving the abdominal wall, sternum, diaphragm, pericardium, and heart. *Surg Gynecol Obstet.* 1958;107:602-14.
10. Davies B, Durán M. The confused identity of Cantrell's pentad: ectopia cordis is related either to thoracoschisis or to a diaphragmatic hernia with an omphalocele. *Pediatr Pathol Mol.* 2003;22:383-90.
11. Baeza HC, Escobar IM, García CL, Sánchez ML, Nájera GH. Pentalogía de Cantrell. Informe de 4 casos. *Rev Med IMSS.* 2008;46:673-6.
12. Medina G, Reyes M, Arteaga M. Ectopia cordis: autopsy findings in four cases. *Pediatr Pathol.* 1991;11:85-95.
13. Fernández IS, López A, Vila JJ, Lluna JM. Cantrell's pentalogy. Report of four cases and their management. *Pediatr Surg Int.* 1997;12:428-31.
14. Diaz HJ. Perioperative management of neonatal ectopia cordis: report of three cases. *Ann Surg.* 1992;30:833-7.
15. Harrison MR, Filly RA, Stanger P, De Lorimier AA. Prenatal diagnosis and management of omphalocele and ectopia cordis. *J Pediatr Surg.* 1982;17:64-6.
16. Jones A, McGrath R, Edwards S, Lilliv J. Immediate operation for ectopia cordis. *Ann Thorac Surg.* 1979;28:484-6.
17. Amato JJ, Zelen J, Talwalkar NG. Single-stage repair of thoracic ectopia cordis. *Ann Thorac Surg.* 1995;59:518-20.
18. Morales J, Patel S, Duff J, Villarreal R, Simpson J. Ectopia cordis and other midline defects. *Ann Thorac Surg.* 2000;70:11-4.
19. Anderson HR. Abnormal positions and relationship of the heart. In: Anderson HR, Beaker JE, McCartney JF, Rigby LM, Shinebourne AE, Tynan M, editors. *Paediatric cardiology.* Vol II. 2nd ed. London: Churchill-Livingstone; 2002. p. 1577-80.