better residual gradients, lower pacemaker rate, and reduced risk of leaflet thrombosis.

FUNDING

This investigation received funding resources from the Spanish Society of Cardiology (SEC) with the grant number: SEC/FEC-INV-CLI 21/023. Alfredo Redondo Diéguez is beneficiary of a *Contrato Rio Hortega* grant from *the Instituto de Salud Carlos III*: CM20/00068. The project was developed thank to a FIS grant (PI21/01188, from *the Instituto de Salud Carlos III*, Madrid, Spain).

AUTHORS' CONTRIBUTIONS

A. Redondo designed the project and, in collaboration with I.J. Amat-Santos and S. Santos-Martínez, wrote the final manuscript. R. Delgado-Arana, C. Baladrón Zorita and J.A. San Roman performed a critical review and approved the final version of the manuscript

CONFLICTS OF INTEREST

I.J. Amat-Santos is proctor for Boston Scientific, Meril Life and Medtronic. There are no other conflicts of interest to declare.

APPENDIX. SUPPLEMENTARY DATA

Supplementary data associated with this article can be found in the online version available at https://doi.org/10.1016/j.rec.2021. 08.010

Brugada phenocopy in a child with pediatric inflammatory multisystemic syndrome caused by SARS-CoV-2

Fenocopia de Brugada en el contexto de síndrome inflamatorio multisistémico pediátrico asociado con el SARS-CoV-2

To the Editor,

Brugada syndrome (BS) is an inherited channelopathy associated with elevated risk of ventricular fibrillation and sudden cardiac death. Its diagnosis is based on a standard electrocardiographic pattern comprising ST-segment elevation > 2 mm in right precordial leads (V₁ and V₂), followed by a negative T wave (type 1 Brugada pattern). This pattern can be spontaneously observed or induced by fever or a provocation test involving sodium channel blockers. However, certain drugs and conditions (eg, electrolyte imbalances, myocardial ischemia) can induce type 1 Brugada pattern in individuals without the congenital syndrome.¹ Riera et al.² named this condition "Brugada phenocopy" (BrP) when it meets a series of diagnostic criteria³: an electrocardiographic pattern compatible with types 1 or 2 Brugada, a plausible cause, normalization of the electrocardiographic pattern after its resolution, low probability of BS, absence of compatible symptoms and personal and family history, a negative genetic study, and a negative provocation test with sodium channel blockers.

In May 2020, reports began to appear of children who developed, weeks after acute SARS-CoV-2 infection, a multisystem

Alfredo Redondo,^{a,b,*} Sandra Santos-Martínez,^{a,b}

Raúl Delgado-Arana,^{a,b} Carlos Baladrón Zorita,^{a,b} J. Alberto San Román,^{a,b} and Ignacio J. Amat-Santos^{a,b}

^aDepartamento de Cardiología, Hospital Clínico Universitario, Valladolid, Spain ^bCentro de Investigación Biomédica en Red de Enfermedades Cardiovasculares (CIBERCV), Spain

* Corresponding author:

E-mail address: alfredoredondo@gmail.com (A. Redondo).

Available online 9 October 2021

REFERENCES

- Tang GHL, Zaid S, Fuchs A, et al. Alignment of Transcatheter Aortic-Valve Neo-Commissures (ALIGN TAVR): Impact on Final Valve Orientation and Coronary Artery Overlap. JACC Cardiovasc Interv. 2020;13:1030–1042.
- Takamatsu M, Fuku Y, Ohya M, Shimamoto T, Komiya T, Kadota K. Lateral Approach for Modifying Hat-Marker Orientation to Minimize Neo-Commissural Overlap During Transcatheter Aortic Valve Replacement. JACC Cardiovasc Interv. 2020;13: e199–e201.
- Redondo A, Valencia-Serrano F, Santos-Martínez S, et al. Accurate commissural alignment during ACURATE neo TAVI procedure. Proof of concept Rev Esp Cardiol. 2021. http://doi.org/10.1016/j.rec.2021.02.004.

https://doi.org/10.1016/j.rec.2021.08.010

1885-5857/ © 2021 Sociedad Española de Cardiología. Published by Elsevier España, S.L.U. All rights reserved.

inflammatory syndrome of variable expressivity that was named pediatric multisystem inflammatory syndrome related to SARS-CoV-2 (SIM-PedS).⁴ These symptoms can present as complete or incomplete Kawasaki disease and in conjunction with gastrointestinal symptoms, shock, hypotension, and myocardial dysfunction.

The cardiac involvement of SARS-CoV-2 can include electrocardiographic changes compatible with BrP. However, no "confirmed" phenocopy has been described in this context.

We present the case of a 12-year-old boy admitted with a 4-day history of abdominal pain, diarrhea, vomiting, and 40 °C fever. At admission, he had blood pressure of 74/41 mmHg (< 5th percentile for his age and weight), tachycardia, and normal oxygen saturation. His overall condition was poor on examination, with cracked lips, conjunctival hyperemia, and strawberry tongue. Blood tests showed elevations in inflammatory markers (C-reactive protein, 32 mg/dL), with NT-proBNP at 14 700 pg/mL and troponin I at 1581 ng/L. Serological tests were positive for immunoglobulin G for SARS-CoV-2. The patient met clinical and analytical criteria compatible with SIM-PedS.

Electrocardiography (figure 1A) revealed type 1 Brugada pattern. Echocardiography showed a left ventricular ejection fraction of 55%, with no other abnormalities.

Given his poor hemodynamic improvement, with blood pressure consistently less than the 5th percentile for his age, he was admitted to the pediatric intensive care unit for vasoactive support. In addition, treatment against SIM-PedS was administered, comprising intravenous immunoglobulin, aspirin, and methylprednisolone, which improved the clinical situation

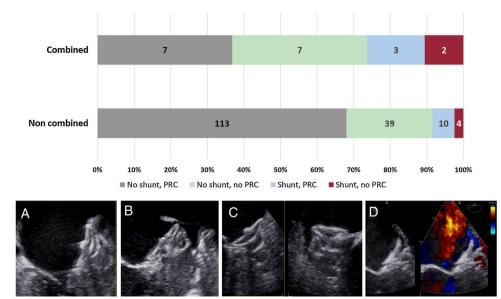

Figure 1. A: electrocardiogram on admission to the pediatric intensive care unit. ST-segment elevation in V1 and V2 (arrows), followed by a negative T wave (type 1 Brugada pattern). B: electrocardiogram at discharge.

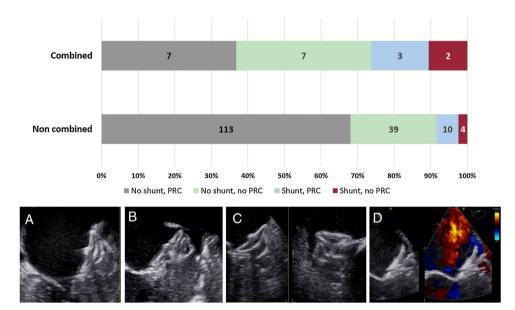

Figure 2. Electrocardiogram during the flecainide test. A: baseline electrocardiogram in the Brugada position. B: electrocardiogram 10 minutes after flecainide infusion.

and gradually reduced the levels of NT-proBNP and troponin. The electrocardiographic abnormalities resolved before hospital discharge (figure 1B).

During follow-up in the pediatric cardiology clinic and to rule out the diagnosis of BS, we expanded the patient and family study. There was no family history suggestive of inherited channelopathy. Electrocardiography in the Brugada position ruled out the presence of this pattern in the patient's parents. A genetic study targeting mutations associated with BS, involving 21 genes, obtained no abnormal findings. Finally, drug provocation testing was performed with flecainide (figure 2), which failed to reveal a concealed Brugada pattern. The patient's legal guardians provided informed consent for the publication of the case.

Cardiac involvement is very common in SIM-PedS. A study of 286 cases of SIM-PedS from 17 European countries⁵ showed that the most common cardiovascular complications were shock, cardiac arrhythmias, pericardial effusion, and coronary dilatation.

Almost half of the patients had reduced ejection fraction and most had troponin elevation, as well as an increase in inflammatory parameters. Electrocardiographic abnormalities were seen in 35.3% of patients at admission; the most common were repolarization abnormalities (ST-segment or T wave) and a prolonged PR interval. However, only one other case has been published of a pediatric patient with SIM-PedS associated with SARS-CoV-2 and with electrocardiographic evidence of type 1 Brugada pattern.⁶ Nonetheless, that study was not expanded to rule out BS. Thus, it cannot be considered to be BrP because it did not meet the abovementioned diagnostic criteria.

FUNDING

None.

AUTHORS' CONTRIBUTIONS

R. Santiago-Cortés is the lead author of the article. M. Clavero Adell and A. Ayerza Casas contributed to the article revision and supervision. D. Palanca Arias, L. Jiménez Montañés, and M. López Ramón worked on the patient's diagnosis and management and also contributed to the drafting of this article.

CONFLICTS OF INTEREST

None.

Rebeca Santiago-Cortés,* Marcos Clavero-Adell, Daniel Palanca-Arias, Lorenzo Jiménez-Montañés, Marta López-Ramón, and Ariadna Ayerza-Casas

Departamento de Cardiología Pediátrica, Hospital Universitario Miguel Servet, Zaragoza, Spain

* Corresponding author:

E-mail address: rebeca.sancor91@gmail.com (R. Santiago-Cortés).

Available online 9 October 2021

REFERENCES

- Baranchuk A, Nguyen T, Ryu MH, et al. Brugada phenocopy: new terminology and proposed classification. Ann Noninvasive Electrocardiol. 2012;17:299–314.
- Riera ARP, Uchida AH, Schapachnik E, Dubner S, Filho CF, Ferreira C. Propofol infusion syndrome and Brugada syndrome electrocardiographic phenocopy. *Cardiol* J. 2010;17:130–135.
- Anselm DD, Evans JM, Baranchuk A. Brugada phenocopy: A new electrocardiogram phenomenon. World J Cardiol. 2014;6:81–86.
- 4. García-Salido A, Antón J, Martínez-Pajares JD, Giralt Garcia G, Gómez-Cortés B, Tagarro A. Documento español de consenso sobre diagnóstico, estabilización y tratamiento del síndrome inflamatorio multisistémico pediátrico vinculado a SARS-CoV-2 (SIM-PedS). An Pediatr (Barc). 2021;94:116 e1-116 e11.
- 5. Valverde I, Singh Y, Sánchez-de-Toledo J, et al. Acute cardiovascular manifestations in 286 children with multisystem inflammatory syndrome associated with COVID-19 infection in Europe. *Circulation*. 2021;143:21–32.
- 6. Piazza I, Ali H, Ferrero P. Brugada-like pattern and myocarditis in a child with multisystem inflammatory syndrome: overlap or differential diagnosis? *Eur Heart J Case Rep.* 2021;5:1–3.

https://doi.org/10.1016/j.rec.2021.08.015

1885-5857/ © 2021 Sociedad Española de Cardiología. Published by Elsevier España, S.L.U. All rights reserved.